

REPORTE DE CASO

Early and severe onset of esophageal dysfunction after laparoscopic sleeve gastrectomy: a case report and review of literature

Inicio temprano y severo de disfunción esofágica después de manga gástrica laparoscópica: reporte de caso y revisión de la literatura

Harold Benites-Goñi^{1,2,3} , Jorge Orrego-Peche³ , Omel Zevallos-Bedregal³ , Luis Marin-Calderón^{2,3} , Lourdes Rosas-Marcos³ , Fernando Palacios-Salas⁴ 

¹ Vicerrectorado de Investigación, Universidad San Ignacio de Loyola, Lima, Perú.

² Clínica San Felipe y SANNA El Golf, Lima, Perú.

³ Hospital Nacional Edgardo Rebagliati Martins, Lima, Perú.

⁴ Clínica Delgado y Oncosalud - AUNA, Lima, Perú.

Received: 2023/09/07
Approved: 2024/01/15
Online: 2024/03/18

Author contribution

Conceptualization: All authors. Investigation: All authors. Supervision: All authors. Validation: All authors. Writing—original draft: All authors. Writing—review and editing: All authors.

Conflicts of interest

The authors have no potential conflicts of interest.

Funding

None.

Cite as

Benites-Goñi H, Orrego-Peche J, Zevallos-Bedregal O, Marin-Calderón L, Rosas-Marcos L, Palacios-Salas F. Early and severe onset of esophageal dysfunction after laparoscopic sleeve gastrectomy: a case report and review of literature. Rev Gastroenterol Peru. 2024;44(1):63-6. doi: 10.47892/rgp.2024.441.1604

ABSTRACT

After bariatric surgery one of the most common complications is dysphagia. The etiology of this disease has not been fully elucidated but it is known that it may be due to structural changes due to surgery. This case describes a 65-year-old female with early and severe onset of dysphagia following laparoscopic sleeve gastrectomy. The patient's final diagnosis was postobesity surgery esophageal dysfunction and laparoscopic proximal gastrectomy with esophagojejunal Roux-en-Y anastomosis was performed. Physicians should be aware of this condition in order to offer early diagnosis and treatment.

Keywords: Esophageal motility disorders; Bariatric surgery; Endoscopy, gastrointestinal (source: MeSH NLM).

RESUMEN

Después de una cirugía bariátrica una de las complicaciones más comunes es la disfagia. La etiología de esta enfermedad no ha sido completamente dilucidada, pero se sabe que puede deberse a cambios estructurales debidos a la cirugía. En este reporte se describe el caso de una mujer de 65 años con disfagia severa de aparición temprana después de una en manga gástrica laparoscópica. El diagnóstico final del paciente fue de una disfunción esofágica posterior a una cirugía de obesidad y se planteó como manejo una gastrectomía proximal laparoscópica con anastomosis esofagoyeyunal en Y de Roux. Hay que tener en cuenta las complicaciones a corto y largo plazo que se pueden presentar luego de cirugías de obesidad para poder realizar un diagnóstico temprano y poder ofrecer un tratamiento adecuado.

Palabras clave: Trastornos de la motilidad esofágica; Cirugía bariátrica; Endoscopia gastrointestinal (fuente: DeCS Bireme).

INTRODUCTION

Obesity and associated metabolic complications are a growing health problem worldwide. Currently, there is a greater implementation of bariatric surgery and with this increase, a higher prevalence of esophageal motor problems and dysphagia has been observed ⁽¹⁾. In fact, dysphagia is one of the most common complications encountered in patients after bariatric surgery. In this report, we present a case of dysphagia after laparoscopic sleeve gastrectomy (LSG) and the approach that was implemented.

CASE REPORT

A 65-year-old woman with no significant previous medical history and normal baseline endoscopy underwent uncomplicated LSG. One year later, she started with dysphagia and progressive regurgitation. Initially, she was managed with proton pump inhibitors and diet for presumed gastroesophageal reflux disease

Correspondence:

Harold Benites-Goñi
Calle Mozart 143, San Borja, Peru, Zip
code: 15037
Telephone number: +51998822811
E-mail: hbenites@usil.edu.pe

(GERD). After three weeks, she also developed retrosternal pain and vomiting, thus endoscopy and high-resolution manometry (HRM) were performed in another institution showing signs of achalasia but with an almost normal integrated relaxation pressure (IRP) value (15.6 mmHg). Suspecting a case of achalasia after sleeve gastrectomy, the patient was initially treated with endoscopic dilatation of LES to 30 mm in two opportunities. However, the patient continued with persistent nausea and vomiting after meals. She was referred to our hospital after not observing clinical improvement in the symptoms.

In our hospital, barium esophagram revealed dilated esophagus without contractions and tapering at the lower esophageal sphincter (LES) (Figure 1). Endoscopy showed a dilated and tortuous lumen with solid food content (Figure 2A). In addition, an open oesophagogastric junction was also observed, transposed without difficulty (Figure 2B). HRM revealed aperistalsis with LES resting pressure of 6 mm Hg and IRP of 7 mmHg without panesophageal pressurization (Figure 3). In addition, tomography was performed to exclude other pathologies in which a marked dilatation and tortuosity of the esophagus were evidenced (Figure 4). After discussion in a multidisciplinary meeting, we supposed that one of the possibilities was that the patient probably had a previously undiagnosed alteration of esophageal motility before LSG or that a *de novo* alteration developed after the surgery. Taking into account that the patient had no previous symptoms and a "normal" endoscopy, a potential diagnosis was: postobesity surgery esophageal dysfunction (POSED) after LSG that was probably mistaken for manometric "primary" achalasia. Surgical treatment was recommended in the absence of clinical improvement with endoscopic dilations and laparoscopic proximal gastrectomy with esophagojejunal Roux-en-Y anastomosis was performed. After surgery, the patient presented a partial improvement in nausea and vomiting, but dysphagia was partially remitted and is now being followed up for 3 months with education on adaptive swallowing methods.

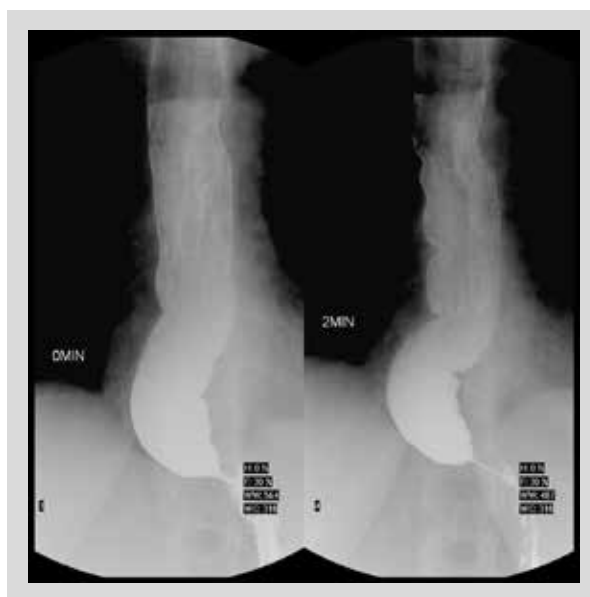

Figure 1. Barium esophagram showing dilated esophagus without contractions and tapering at the lower esophageal sphincter.

Ethical considerations

Confidentiality of data: The authors declare that they have followed the protocols of their work center on the publication of patient data. **Right to privacy and informed consent:** The authors declare that no patient data appear in this article.

DISCUSSION

Obesity is a global epidemic that we must control since it is associated with the development of metabolic diseases such as diabetes, cardiovascular disease, and cerebrovascular disease ⁽²⁾. Moreover, obesity is associated

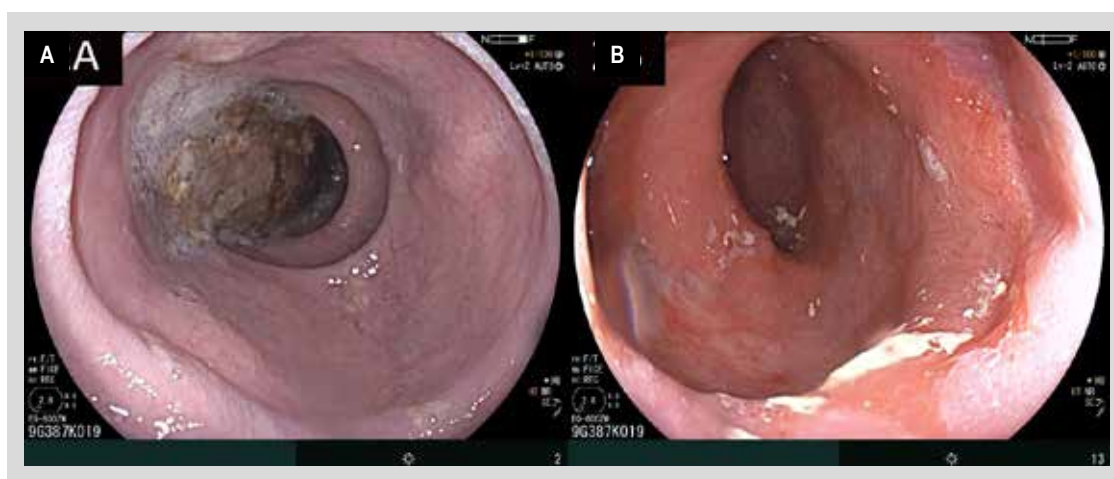

Figure 2. A) Endoscopy showing a dilated and tortuous esophagus with solid food content. B) Open lower esophageal sphincter.

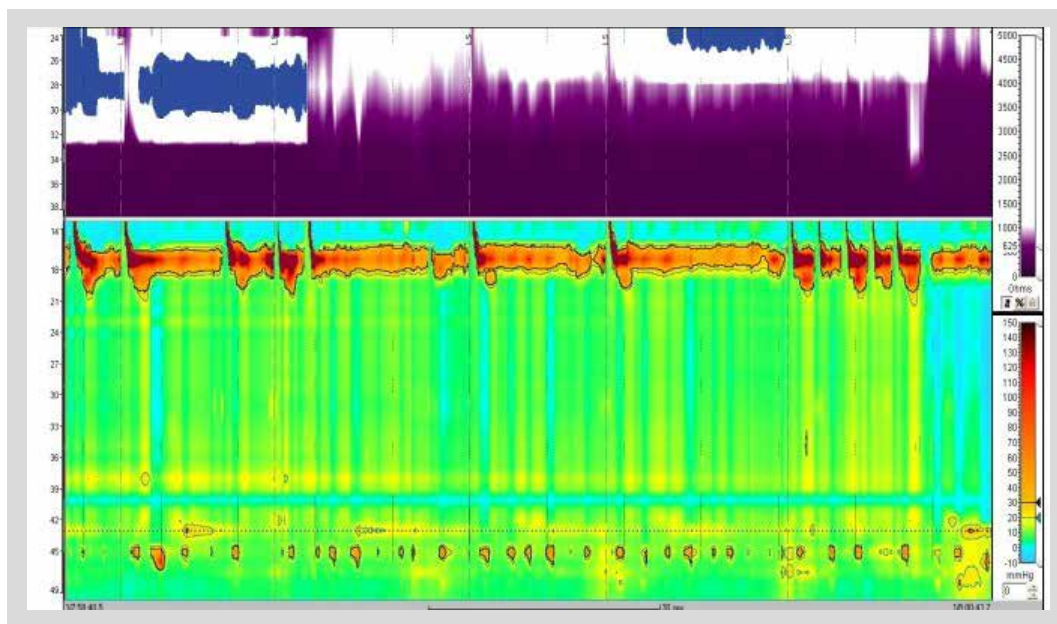

Figure 3. High-resolution manometry with aperistalsis with LES resting pressure of 6 mm Hg and IRP of 7 mmHg.

with digestive disorders including GERD and esophageal dysmotility⁽³⁾. This report describes a case of alteration of esophageal motility that developed after bariatric surgery, an entity that is being increasingly recognized due to recent publications^(4,5).

In a recent publication, Miller *et al.* describe that the presence of dysphagia is one of the most common long-term complications after bariatric surgery⁽¹⁾. Kalarchian *et al.* based on self-reported symptoms found a prevalence of dysphagia symptoms at least once weekly of 43.9% and 16.7% at 1 year after LSG and Roux-en-Y Gastric Bypass (RYGB), respectively⁽⁶⁾. Taking into account the high

incidence rate of dysphagia in post-operative bariatric surgery patients, we must develop a management protocol that allows us to adequately assess esophageal motility.

As in most cases of dysphagia, performing an upper endoscopy should be the first step to be taken, since it can help us finding obstructive structural alterations such as strictures, esophagitis, and neoplasia. In addition, performing physiological tests such as barium esophagography and HRM will allow us to know how esophageal motility is after surgery. It is crucial to know the type of surgery performed and the time of evolution for the appearance of dysphagia, since it will allow us to guide the work plan. The effects on esophageal motility that can occur after LSG are: decreased LES resting pressures; decreased esophageal contractile vigor and increased frequency of ineffective peristalsis; and increased gastroesophageal pressure gradient (GEPG) and intragastric pressure (IGP)⁽⁷⁻¹⁰⁾. The changes that can be seen after RYGB are: increased rates of ineffective esophageal motility without consistent changes in overall esophageal body amplitudes; unchanged LES pressures or length; and decreased IGP and GEPG^(7,10-12).

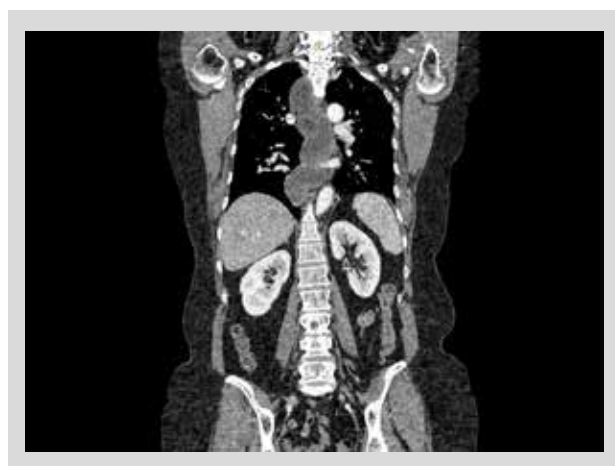

Figure 4. Tomography showing dilatation and tortuosity of the esophagus without obstructing masses.

The etiology of the appearance of digestive symptoms may be associated with the appearance of changes in the dynamic motility of the esophagus after surgery⁽¹⁾. Miller *et al.* found a higher prevalence of esophageal motility disorders after bariatric surgery, mainly achalasia and POSED⁽¹⁾. The appearance of these two types of esophageal motility disorders does not have a clear etiology, but it is postulated that the appearance of de novo achalasia after bariatric surgery may be caused by inadvertent disruption of the vagus nerve during surgery leading to

esophageal dysmotility⁽¹³⁾. On the other hand, POSED may develop due to an increase pressure in the gastric zone of a noncompliant postoperative stomach after RYGB or because an increased esophageal afterload exerted by LSG⁽¹⁴⁾. This “functional” obstruction distal to the LES may cause achalasia-like pattern, with absent esophageal peristalsis and normal IRP.

Our case has the particularity of a rapid and torpid onset of symptoms. It could be thought that the changes that developed in this patient already had them previously, however the patient had a “normal” endoscopy and no symptoms of dysphagia prior to surgery, which reinforces the idea that the cause of the changes in esophageal motility were due to the bariatric surgery. Moreover, during the second surgery in our hospital, surgeon reported that the vertical gastrectomy from the gastroesophageal junction was very close to the other gastric wall leaving a narrowed gastric pouch. Probably this factor was the cause of the increase in IGP and the subsequent development of POSED.

Experience in the management of POSED and achalasia post bariatric surgery is limited to date. However, there is growing evidence in favor of per-oral endoscopic myotomy (POEM) or Heller surgery in cases of achalasia having good symptomatic outcome⁽¹⁵⁾. Miller *et al.* describe that in the five cases of POSED they found, endoscopic management with dilation and POEM were offered for two patients, education on adaptive swallowing methods for another two, and surgical management was suggested to one patient but was lost on follow-up. Ravi *et al.* presented four cases of pseudoachalasia secondary to bariatric surgery and in these cases, therapeutic reduction of elevated gastric pressures by dilation of the gastrojejunal anastomosis or conversion of LSG to RYGB led to symptomatic improvement⁽¹⁴⁾. With little information on the best choice for this type of disease, we opted for surgery with clinical improvement and subsequent follow-up. Despite not yet having a long-term follow-up, the relatively prompt improvement of persistent nausea and vomiting is noteworthy.

This case reinforces the importance of having a quality endoscopy systematic previous a bariatric surgery. An endoscopy with a systematic evaluation will allow us not only to see anatomical alterations like esophagitis, hiatal hernia, tumors, premalignant conditions, etc., but it will also allow us to suspect functional alterations and take a biopsy to detect *Helicobacter pylori*. Likewise, patients with suspected GERD should undergo preoperative pH and manometry test.

In conclusion, the approach to dysphagia in patients after bariatric surgery should be carried out in a systematic way, guiding us to recognize potential complications such as achalasia or POSED. Timely diagnosis will allow us to offer the best therapy directed at the abnormality generated by surgery (increased LES pressure or intragastric pressure). Despite having potential therapeutic tools for the

management of achalasia after bariatric surgery, we still need more studies to define the best therapeutic strategy for patients with POSED.

REFERENCES

1. Miller AT, Matar R, Abu Dayyeh BK, Beran A, Vela MF, Lacy BE, *et al.* Postobesity Surgery Esophageal Dysfunction: A Combined Cross-Sectional Prevalence Study and Retrospective Analysis. *Am J Gastroenterol.* 2020;115(10):1669-1680. doi: 10.14309/ajg.0000000000000733.
2. Silveira Rossi JL, Barbalho SM, Reverete De Araujo R, Bechara MD, Sloan KP, Sloan LA. Metabolic syndrome and cardiovascular diseases: Going beyond traditional risk factors. *Diabetes Metab Res Rev.* 2022;38(3):e3502. doi: 10.1002/dmrr.3502.
3. Nam SY. Obesity-Related Digestive Diseases and Their Pathophysiology. *Gut Liver.* 2017;11(3):323-334. doi: 10.5009/gnl15557.
4. Nguyen AD. Impact of bariatric surgery on gastroesophageal reflux disease and esophageal motility. *Curr Opin Gastroenterol.* 2021;37(4):364-371. doi: 10.1097/MOG.0000000000000745.
5. Montana L, Colas PA, Valverde A, Carandina S. Alterations of digestive motility after bariatric surgery. *J Visc Surg.* 2022;159(1):S28-S34. doi: 10.1016/j.jviscsurg.2022.01.006.
6. Kalarchian MA, King WC, Devlin MJ, White GE, Marcus MD, Garcia L, *et al.* Surgery-related gastrointestinal symptoms in a prospective study of bariatric surgery patients: 3-year follow-up. *Surg Obes Relat Dis.* 2017;13(9):1562-1571. doi: 10.1016/j.soard.2017.03.028.
7. Tolone S, Savarino E, de Bortoli N, Frazzoni M, Frazzoni L, Savarino V, Docimo L. Esophageal High-Resolution Manometry Can Unravel the Mechanisms by Which Different Bariatric Techniques Produce Different Reflux Exposures. *J Gastrointest Surg.* 2020;24(1):1-7. doi: 10.1007/s11605-019-04406-7.
8. Balla A, Meoli F, Palmieri L, Corallino D, Sacchi MC, Ribichini E, *et al.* Manometric and pH-monitoring changes after laparoscopic sleeve gastrectomy: a systematic review. *Langenbecks Arch Surg.* 2021;406(8):2591-2609. doi: 10.1007/s00423-021-02171-3.
9. Braghetto I, Korn O. Late esophagogastric anatomic and functional changes after sleeve gastrectomy and its clinical consequences with regards to gastroesophageal reflux disease. *Dis Esophagus.* 2019;32(6):doz020. doi: 10.1093/dote/doz020.
10. Jaruvongvanich V, Matar R, Ravi K, Murad MH, Vantanasiri K, Wongjarupong N, *et al.* Esophageal Pathophysiologic Changes and Adenocarcinoma After Bariatric Surgery: A Systematic Review and Meta-Analysis. *Clin Transl Gastroenterol.* 2020;11(8):e00225. doi: 10.14309/ctg.0000000000000225.
11. Mejía-Rivas MA, Herrera-López A, Hernández-Calleros J, Herrera MF, Valdovinos MA. Gastroesophageal Reflux Disease in Morbid Obesity: The Effect of Roux-en-Y Gastric Bypass. *Obes Surg.* 2008;18(10):1217-1224. doi: 10.1007/s11695-008-9474-2.
12. Merrouche M, Sabaté JM, Jouet P, Harnois F, Scaringi S, Cofin B, *et al.* Gastro-Esophageal Reflux and Esophageal Motility Disorders in Morbidly Obese Patients before and after Bariatric Surgery. *Obes Surg.* 2007;17(7):894-900. doi: 10.1007/s11695-007-9166-3.
13. Shah RN, Izanec JL, Friedel DM, Axelrod P, Parkman HP, Fisher RS. Achalasia Presenting After Operative and Nonoperative Trauma. *Dig Dis Sci.* 2004;49(11-12):1818-1821. doi: 10.1007/s10620-004-9577-0.
14. Ravi K, Sweetser S, Katzka DA. Pseudoachalasia secondary to bariatric surgery: Pseudoachalasia in bariatric surgery. *Dis Esophagus.* 2016;29(8):992-995. doi: 10.1111/dote.12422.
15. Aiolfi A, Tornese S, Bonitta G, Rausa E, Micheletto G, Bona D. Management of Esophageal Achalasia after Roux-en-Y Gastric Bypass: Narrative Review of the Literature. *Obes Surg.* 2019;29(5):1632-1637. doi: 10.1007/s11695-019-03774-y.